BLC001406-0001

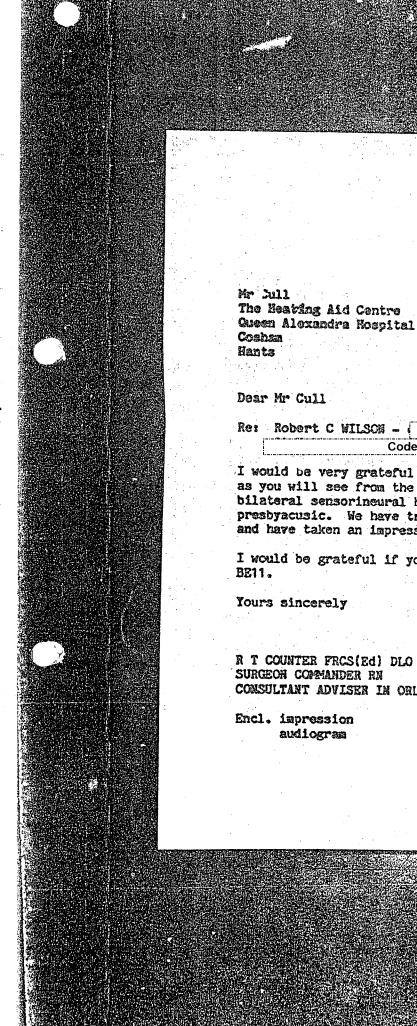

ENT 001446

2412

30 October 1984

Dear Mr Cull

Ret	Robert	C WILSON	- (Code A	
×			Code A		

I would be very grateful if you could see this man who as you will see from the enclosed audiogram, has a bilateral sensorineural hearing loss which is undoubtedly presbyacusic. We have tried him with a left sided aid and have taken an impression for that side.

I would be grateful if you could supply him with a

Yours sincerely

R T COUNTER FRCS(Ed) DLO SURGEON COPMANDER RN CONSULTANT ADVISER IN ORL

Encl. impression audiogram

BLC001406-0002

Code A